Doppler Ultrasound In Gestational Trophoblastic Disease

*Saeed M, MD**

**Lecturer, Department of Obstetrics and Gynecology, Ain Shams University*

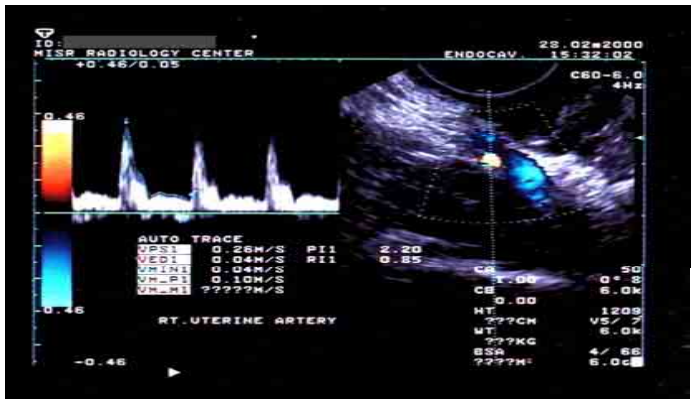

Transvaginal Doppler Ultrasonography for the right uterine artery in a case of vesicular mole showing RI of 0.85

Transvaginal Doppler Ultrasonography for the left uterine artery in a case of invasive mole showing RI of 0.44

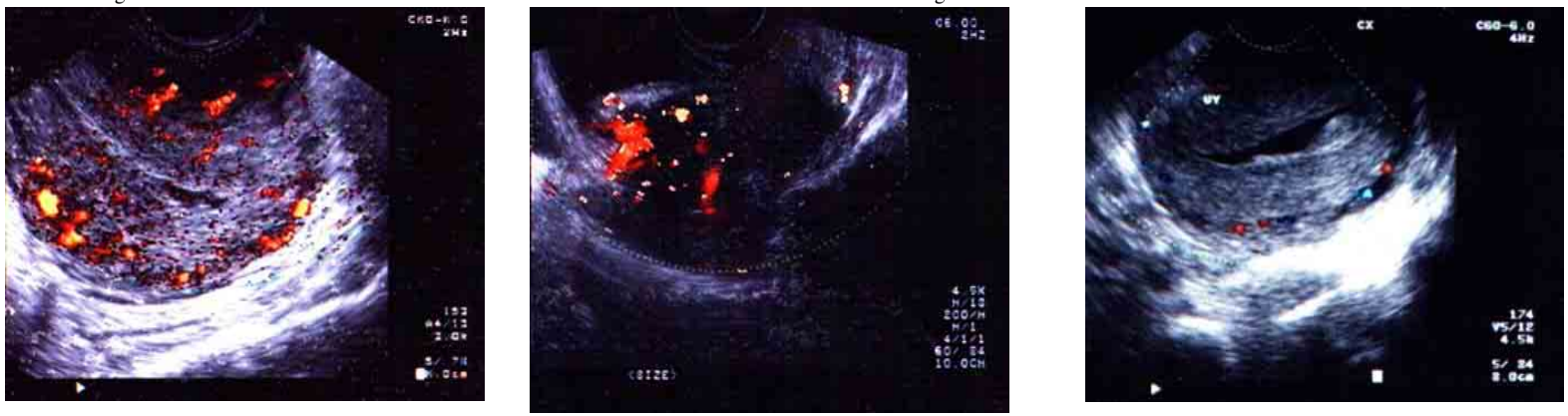

Transvaginal Doppler Ultrasonographic myometrial color mapping of a patient with persistent trophoblastic tumor (PTT): at time of diagnosis (left) and after 2 months (center) and 6 months (right).